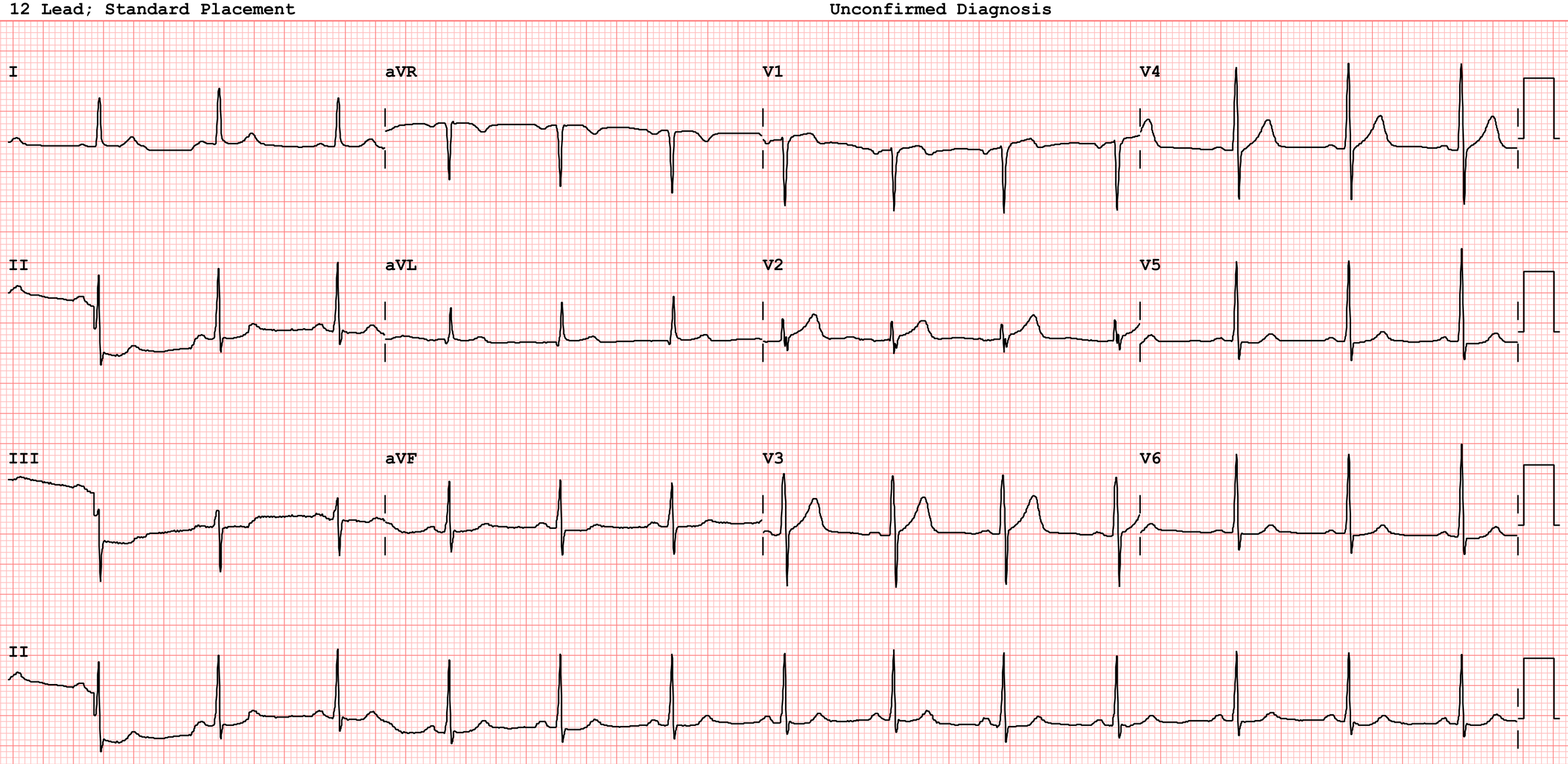
VADDEPELLY RAJAIAH 01/03/2021 18:33:21

50 Years Male SRINIVASA HEART CENTRE,HNK,WGL.

Rate	80	. SINUS RHYTHM.....normal P axis, V-rate 50- 99
RR	750	. ABNORMAL R-WAVE PROGRESSION, EARLY TRANSITION.....QRS area>0 in V2
PR	142	. MINIMAL ST ELEVATION, ANTERIOR LEADS.....ST >0.10mV, V1-V4
QRSD	69	. BASELINE WANDER IN LEAD(S) I,III,aVL,V1,V2,V3,V5,V6
QT	316	
QTcB	365	
QTcF	348	
--AXIS--		
P	65	
QRS	25	
T	21	

- OTHERWISE NORMAL ECG -

12 Lead; Standard Placement Unconfirmed Diagnosis



Device: Speed: 25 mm/sec Limb: 10 mm/mV Chest: 10.0 mm/mV F 60~ 0.15-150 Hz 100B CL P?